

Case Report

# A CLINICAL CASE STUDY OF SARIVA KSHARA SUTRA WITH PARTIAL FISTULECTOMY IN THE MANAGEMENT OF BHAGANDARA (FISTULA-IN-ANO)

\*Dr. Shah Niket Devendra

Parul Institute of Ayurveda, Parul University, Waghodia, Vadodara, India

Received 15th May 2022; Accepted 07th June 2022; Published online 19th July 2022

#### Abstract

Ayurveda, Bhagandara is considered as one of the Ashta Mahagaroga (8 major disease) by Sushruta due to more recurrence rate. In present era anorectal disorders are increasing, due to sedentary lifestyle and other factors. The word Bhagandara is composed of 2 words Bhaga and Darana, it is a common disease occurring in Anorectal region around the anus which extends up to Genitalia. The formation of Pidika leads to development of Bhagandara it is characterized by opening around the Guda Pradesh with painful Discharge. Bhagandara is treated by different modalities modern science but till day no single modalities have proven to be complete one for Fistula, Kshara Sutra therapy is the unique specialized Para surgical procedure which is used in Fistula in Ano. The present study was undertaken to assess the modified way to treat fistula-in-ano with Sariva Kshara Sutrawith partial fistulectomy. Case was taken from OPD/IPD of Shah Piles Fistula Hospital, Ahmedabad.

CASE 1: -Age 23 yrs. Male Patient presenting with pain, swelling, discharge in scrotal to anterior anal canal (scrotal extension) was examined in Shalya OPD treated with *Sariva Kshara Sutra with partial fistulectomy* considering it an ideal procedure in the treatment of *Bhagandara* as it cuts and curettes the unhealthy tissue present inside the fistulous tract preserving the Sphincter.

Keywords: Bhagandara, Fistulain Ano, Sariva Kshara Sutrawith partial fistulectomy, recurrent fistula.

# INTRODUCTION

Bhagandara can be correlated with fistula in ano, Bhagandara means which cause splitting or discontinuity in the region of Bhaga, Guda, Basti region (Shastri Kaviraj Ambikadatta et al.). It is one among Ashtamahagada (Shastri Kaviraj Ambikadatta et al.), in modern fistula word is derived from a Latin word, a reed, pipe, or flute. It is an abnormal communication between anal canal and rectum with exterior (perianal skin) is called fistula in ano (Shenoy K Rajgopal et al.), it usually results from an anorectal abscess which burst spontaneously or opened in adequately. In this study we found the recurrent fistula extended up to base of the scrotum in which pain, swelling, redness, pus discharge from base of the scrotum. Goodsall's Rule for predicting the tract of fistula is diagnosed with flexible copper probe it opens into the anterior anal canal. Application of Kshara Sutra in anorectal disease has become more popular due to its easy approach and low rate of recurrence. In this case study, Fistula in ano was treated by Sariva Kshara Sutra with partial fistulectomy which was cured, and no further complaints and recurrence were found during and follow up period. It is more important among Shastra and Anushastra Karma, Kshara having the Chedana, Bhedana, Lekhanaalso Tridoshaghna properties

# CASE REPORT

Gender - Male Age - 23 yrs. Occupation –Clerk at Kalupur Bank Date of admission - 29/10/2020 Date of recovery - 13/01/2021 Chief complaints and duration - Patient complaints of pain,

# \*Corresponding Author: Dr. Shah Niket Devendra

swelling, since the last 7-8 days.

Parul Institute of Ayurveda, Parul University, Waghodia, Vadodara, India.

H/O Present illness 23 yrs. young male patient present with complaints of painful swelling with discharge at anterior aspect of base of scrotum, with induration on 28/10/2020 at our OPD. Presently, on examination patient had discharging wound in the anterior perineum below the scrotum was very painful with tenderness, diagnosis was confirmed by MRI on 26/10/2020. Suggestive of high scrotal anal fistula internal opening at 12 o clock position. Recurrence of fistula in Ano found. No past medical History

General Examination

- GC moderate
- CVS S1 S2 Heard
- Pulse 82/min, BP-120/70mmhg
- RS B/L Air entry is clear
- Digestive system Appetite -Normal, Bowel- Normal

Preparation of *Kshara Sutra* Snuhi Ksheera= 11 coatings Snuhi Ksheera + Sariva Kshara = 7 coatings Snuhi Ksheera + Haridra Churna= 3 coatings

This was prepared in the hospital using Barbour's linen thread No. 20, one coating was applied each day and kept for drying the *Kshara Sutra* cabinet. A total of 21 days was needed to complete the preparation of thread. After these threads were cut in 2 sizes medium length 25cm, small 16cm length and packed in a sterile sealed pack after packing in the UV cabinet with a small pack of silica inside to absorb moisture, all of these were packed in airtight container and stored keep it away from contact with any moisture (Deshapande and Pathak, 1965). As a Pre-operative measure's patient is advised to routine investigations like CBC, PLT, CT, BT, RBS, HIV, HbSAg, CREATE, SGPT, URINE ROUTINE was done, all reports found within normal limit. Then patient consent was taken and posted for operation.

## On local examination

#### MRI Report:-



#### **Pre-operative**

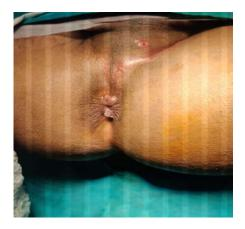

Under Spinal Anesthesia first the patient will be kept in lithotomy position and perianal region will be cleaned with antiseptic lotions and draped. Looking at the type of Bhagandara, partial fistulectomy is done leaving the sphincter. Later gloved finger will gently be introduced into the rectum. Then a suitable selected probe will be passed through the external opening of fistula. The tip of the probe will be forwarded along the path of least resistance and will be guided by the finger in rectum to reach into the lumen of anal canal through the internal opening and its tip will be finally directed to come out of anal orifice. Then a suitable length of surgical linen thread No.20 will be taken and threaded into the eye of probe. Thereafter the probe will be pulled out through the anal orifice, to leave the thread behind in the fistulous track. The two ends of the thread will be then tied together with a moderate tightness outside the anal canal.

#### **Post operative:**

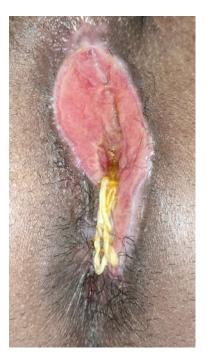

Proper analgesics & anti biotics were prescribed along with sitz bath with proper dressing was given follow up:-

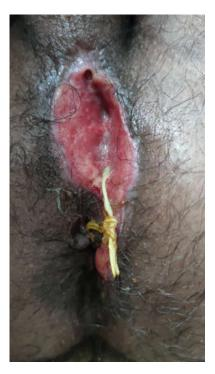

Patient was asked to visit hospital every week for observation. After 20 days of surgery surgical linen thread No.20 will be replaced by Sariva Kshara sutra and that it will be kept on changing every week till cut through and the wound is healed.

## **Final result:**

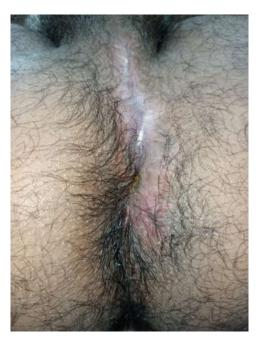

### Observation

Initially the wound was allowed to heal by itself with proper betadine and hydrogen peroxide dressing the intersphincteric length of track was 2.5 cm. which got cut through. Patient was asked to visit hospital every week till complete healing was achieved. No sign and symptom of recurrence were observed.

## Conclusion

Now days *Kshara Sutra* is the first choice of treating the cases of fistula in ano even in recurrent and complex high anal fistulas. Giving the best results *Kshara Sutra with partial fistulectomy* requires minimal general surgical setup, equipment's, and instruments to achieve the goal of treatment it is necessary to practice *Kshara Sutra* therapy by surgeons. It helps in formation of healthy granulation tissue there by inducing a long healing pattern in depth of tissue, it also removes fibrous tissue and ultimately drains creating a healthy base for healing tract preserving the sphincters.

# REFERENCES

- Shastri Kaviraj Ambikadatta, Sushruta Samhita, Ayurveda Tatva Sandeepika, 2016 edition, Varanasi,
- Chaukhambha Sanskrit Samsthana, Nidana Sthana, 4/4, page no,317
- Shastri Kaviraj Ambikadatta, Sushruta Samhita, Ayurveda TatvaSandeepika, Hindi commentary, 1997th edition, Reedition 2016, Varanasi, Chaukhamba Sanskrit Samsthana, Sutrasthana,30/4-5, page no,165
- Shenoy K Rajgopal, Shenoy Anita, Manipal Manual of Surgery, 4th edition 2014, New delhi, CBS Publishers, p799
- Shastri KavirajAmbikadatta, Sushruta Samhita, Ayurveda Tatva Sandeepika, 2016 edition, Varanasi, Chaukhambha Sanskrit Samsthana, Sutrasthana,11/3,p-45
- Deshapande, P G Pathak SN, The treatment of Fistula in ano with kshara sutra treatment, Nagarjuna edition, Varanasi, 1965; p 361-367.

\*\*\*\*\*\*